

Vagus Nerve (Anatomy & Physiology: Seeley, Stephens, Tate)

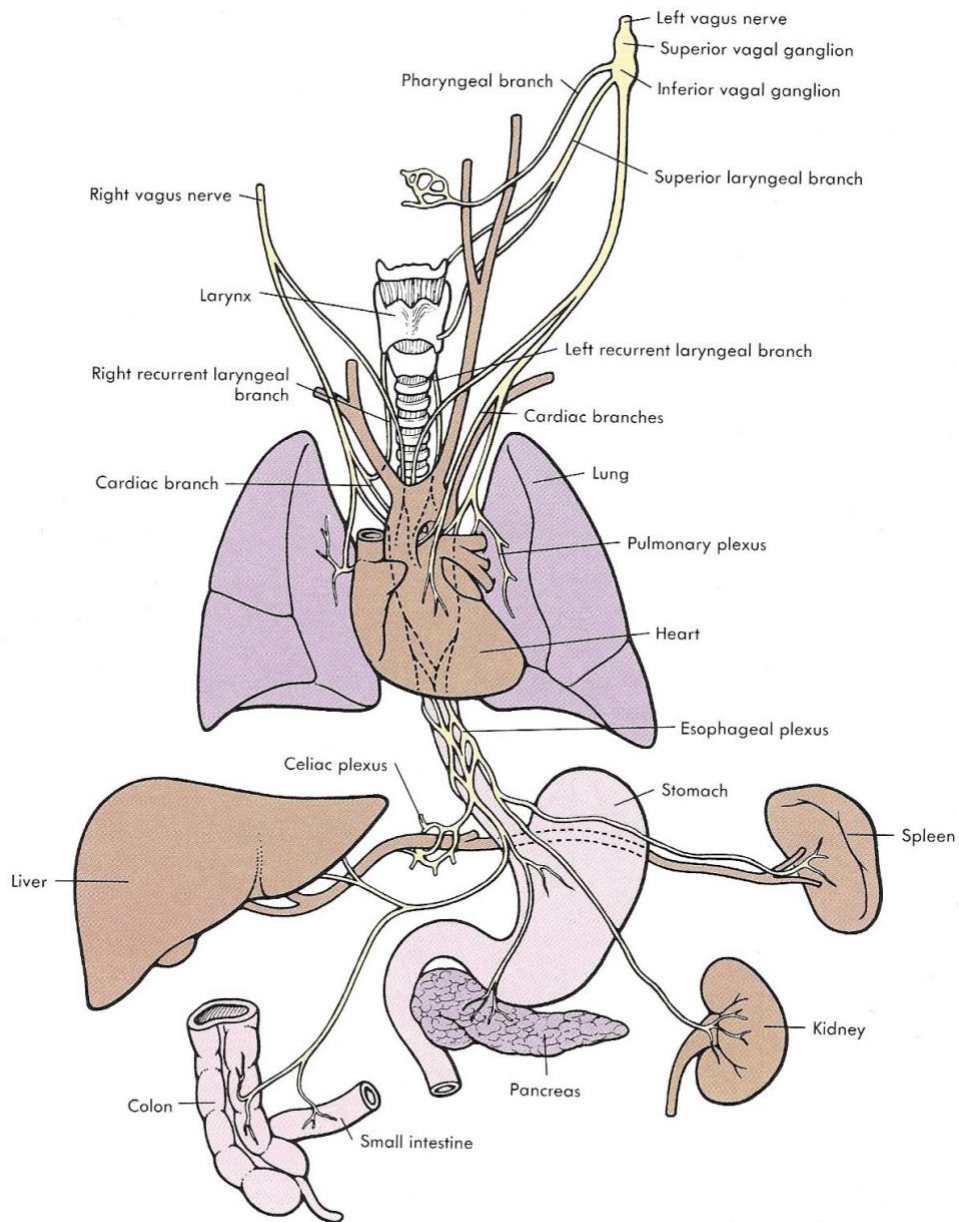

Figure 14-22 Cranial nerve X, vagus.